

## Retinal Projections in the Himé Salmon (Landlocked Red Salmon, *Oncorhynchus nerka*)

TAKASHI SHIGA<sup>1</sup>, YOSHITAKA OKA<sup>2</sup>, MASAHIKO SATOU,  
NAOTO OKUMOTO<sup>3</sup> and KAZUO UEDA

Zoological Institute, Faculty of Science, University of Tokyo,  
Tokyo 113, and <sup>3</sup>National Research Institute of Aquaculture,  
Nikko Branch, Nikko 321-16, Japan

**ABSTRACT**—The retinofugal projections in the himé salmon (landlocked red salmon, *Oncorhynchus nerka*) were studied by means of the Fink-Heimer method, and the anterograde horseradish peroxidase and cobaltic-lysine methods. The major projections were found on the contralateral side in the nucleus anterioris periventricularis of the preoptic area, the nucleus opticus dorsomedialis, the nucleus commissuralis posterioris, the nucleus geniculatus lateralis, the nucleus opticus accessorius, the area pretectalis and the optic tectum. Direct retinal projections were not found within the nuclear boundaries of the area ventralis telencephali pars supracommissuralis and the nucleus preopticus periventricularis which are known to play important roles in sexual behavior.

### INTRODUCTION

In the himé salmon (landlocked red salmon, *Oncorhynchus nerka*), Takeuchi *et al.* [1] have shown that the key stimulus for the male courtship behavior is visual. Newcomb *et al.* [2] have reached a similar conclusion in the rainbow trout. On the other hand, localized brain lesion and stimulation experiments have shown that several restricted regions within the telencephalic and preoptic areas including the area ventralis telencephali pars supracommissuralis and the neighboring posterior ventral telencephalon (Vs-pVv), and the nucleus preopticus periventricularis (NPP) of the medial preoptic area (MPOA) are involved in the sexual behavior of himé salmon [3-6] and other fish species [7-13]. To understand the visual information processing in the brain during the sexual behavior, it is indispensable, in the first place, to know the retinal projection areas and then the relationship between these areas and the

brain regions mentioned above which are supposed to be involved in the various aspects of the sexual behavior. In the present study, we examined the retinal projection areas of the himé salmon by means of Fink-Heimer method, and the anterograde HRP and cobaltic-lysine methods.

### MATERIALS AND METHODS

#### *Fish*

We used 41 male and female himé salmon (landlocked red salmon, *Oncorhynchus nerka*). Twenty-one fish were 25.0-31.5 cm in body length and were captured at the mouth of a river flowing into Lake Chuzenji (Nikko City, Japan) in September and October, during a homeward migration about 3 years after hatching. Twenty fish were 20.0-34.0 cm in body length and were obtained from May to August in a pond of National Research Institute of Aquaculture, Nikko branch, where they had been cultured for about 3 years.

#### *Fink-Heimer method*

Nine fish were used. The fish were anesthetized by immersing them in a 0.03% tricaine methanesulfonate (MS 222) solution. The right eye was enucleated unilaterally and the orbit was

Accepted January 13, 1989

Received October 12, 1988

<sup>1</sup> Present address: Department of Anatomy, Yamagata University School of Medicine, Yamagata 990-23, Japan.

<sup>2</sup> To whom all correspondence should be addressed.

filled with vaseline and dental resin. The fish were allowed to survive for 12–32 days at 9°C.

After the survival period, the fish were anesthetized with 0.03% MS 222 and perfused through the conus arteriosus with 0.7% NaCl solution, followed by 10% formalin-saline. The brains were removed from the skull and were postfixed in 10% formalin containing 10% sucrose for more than two weeks at 4°C. The brains were embedded in egg yolk, serial frontal sections were cut at 30  $\mu$ m on a freezing microtome, and every fifth section was stained according to Ebbesson's modification of the Fink-Heimer method (Method 7 of [34]). The adjacent sections were stained with cresyl violet for histological identifications.

#### HRP method

Twenty-four fish were used. Eight to 20  $\mu$ l of 20–25% HRP (Toyobo, Grade I-C) were applied in four ways as follows. First group (two fish) received unilateral intraocular HRP injection using a microsyringe. In the remaining three groups (22 fish), the conjunctival membrane surrounding the eye was excised and the extraocular muscles were severed. After cutting the optic nerve close to the eye ball, the eye ball was removed. In the second group (two fish), a glass capillary with a tapered tip filled with the HRP solution was pricked into the proximal end of the cut optic nerve and the capillary was secured using vaseline and dental resin. In the third group (17 fish), the cut optic nerve was drawn into a polyethylene tube. Vaseline was used to secure the tube to the orbit, and the tube was filled with the HRP solution using a microsyringe. After filling the tube, the open end of the tube was sealed with vaseline and the orbit was covered with the dental resin. In the fourth group (three fish), a piece of Gelfoam (Japan Upjohn Ltd.) soaked in the HRP solution was placed on the cut end of the optic nerve and the orbit was filled with vaseline.

The fish were postoperatively maintained at 9°C. One to 14 days after the HRP-injection, they were reanesthetized with MS 222 and were perfused through the conus arteriosus with 0.7% NaCl solution containing 5 IU/ml heparin, followed by the primary fixative containing 1% paraformaldehyde and 1.25% glutaraldehyde in 0.1 M phosphate buffer (pH 7.4) and then the secondary

fixative containing 2.5% glutaraldehyde and 10% sucrose in 0.1 M phosphate buffer (pH 7.4). Immediately afterwards, the brains were dissected out and immersed in a 0.1 M phosphate buffer containing 30% sucrose for 12–24 hr. Serial frontal sections were cut at 40–60  $\mu$ m on a freezing microtome and mounted on gelatinized slides. The sections were processed using Mesulam's tetramethylbenzidine method [35] and were counterstained with neutral red.

#### Caobaltic-lysine method

Eight fish were used. Under the MS 222 anesthesia, 10–20  $\mu$ l of cobaltic lysine complex, prepared according to Görös *et al.* [36], was applied unilaterally using the polyethylene tube in the same way as mentioned in the HRP method.

After the survival period between 7 and 14 days (at 9°C), the fish was decapitated. After dissecting out the brain, it was immersed in the 100 mM dibasic sodium phosphate solution saturated with H<sub>2</sub>S for 20–30 min, fixed in 70% ethanol overnight, dehydrated, and embeded in paraffin. Serial frontal sections were cut at 40–50  $\mu$ m and mounted on gelatinized slide. The CoS precipitate was intensified using the sodium tungstate developer according to Görös *et al.* [36], and the sections were counterstained with neutral red.

#### Nomenclature

The terminology of the brain areas and nuclei was mainly after Northcutt and Davis [37] for the telencephalon, and Billard and Peter [38] and Nieuwenhuys and Pouwels [39] for the diencephalon and the mesencephalon (except optic tectum). We used the terminology of Vanegas *et al.* [40] for the optic tectum.

#### ABBREVIATIONS

|     |                                                     |
|-----|-----------------------------------------------------|
| AP  | area pretectalis                                    |
| C   | cerebellum                                          |
| Dc  | area dorsalis telencephali pars centralis           |
| Dd  | area dorsalis telencephali pars dorsalis            |
| Dld | area dorsalis telencephali pars lateralis dorsalis  |
| Dlv | area dorsalis telencephali pars lateralis ventralis |
| Dm  | area dorsalis telencephali pars medialis            |
| Dp  | area dorsalis telencephali pars posterioris         |
| FDM | fasciculus dorsomedialis tractus optici             |

|      |                                           |
|------|-------------------------------------------|
| FR   | fasciculus retroflexus                    |
| H    | habenula                                  |
| HOC  | horizontal commissure                     |
| LI   | lobus inferioris                          |
| LL   | lemniscus lateralis                       |
| LPOA | lateral preoptic area                     |
| LV   | nucleus lateralis valvulae                |
| mOT  | main optic tract                          |
| NAPv | nucleus anterioris periventricularis      |
| NAT  | nucleus anterior tuberis                  |
| NC   | nucleus corticalis                        |
| NCP  | nucleus commissuralis posterioris         |
| NDL  | nucleus dorsolateralis thalami            |
| NDLI | nucleus diffusus lobi inferioris          |
| NDM  | nucleus dorsomedialis thalami             |
| NDTL | nucleus diffusus tori lateralis           |
| NE   | nucleus entopeduncularis                  |
| NG   | nucleus glomerulosus                      |
| NGL  | nucleus geniculatus lateralis             |
| NLTm | nucleus lateralis tuberis pars medialis   |
| NNO  | nucleus nervi oculomotorii                |
| NOA  | nucleus opticus accessorius               |
| NODM | nucleus opticus dorsomedialis             |
| NP   | nucleus pretectalis                       |
| NPG  | nucleus preglomerulosus                   |
| NPO  | nucleus preopticus                        |
| NPP  | nucleus preopticus periventricularis      |
| NPPv | nucleus posterioris periventricularis     |
| NPT  | nucleus posterior tuberis                 |
| NR   | nucleus rotundus                          |
| NRL  | nucleus recessus lateralis                |
| NVM  | nucleus ventromedialis thalami            |
| NSV  | nucleus saccus vasculosus                 |
| OB   | olfactory bulb                            |
| OC   | optic chiasm                              |
| ON   | optic nerve                               |
| OT   | optic tract                               |
| PC   | posterior commissure                      |
| SAC  | stratum album centrale                    |
| SFGS | stratum fibrosum et griseum superficiale  |
| SGC  | stratum griseum centrale                  |
| SM   | stratum marginale                         |
| SO   | stratum opticum                           |
| SPV  | stratum periventriculare                  |
| SV   | saccus vasculosus                         |
| TEL  | telencephalon                             |
| TeO  | optic tectum                              |
| TL   | torus longitudinalis                      |
| TMC  | tractus mesencephalocerebellaris anterior |
| TOA  | tractus opticus accessorius               |
| TOI  | tractus opticus intermedius               |
| TOL  | tractus opticus lateralis                 |
| TOM  | tractus opticus medialis                  |
| TS   | torus semicircularis                      |
| Vp   | area telencephali pars postcommissuralis  |

## RESULTS

The retinal projections were examined in the present experiments using three different methods: the Fink-Heimer, HRP, and cobalt-lysine methods. Although the results obtained using these methods were essentially similar, the cobalt-filling method was most sensitive and revealed the most extensive retinal projections. Therefore, the following description is mainly based on the results obtained using the cobalt-filling method.

In the present study, cobalt-filled fibers of passage were characterized by a smooth, elongated appearance. Terminal areas were characterized by randomly oriented thin varicose fibers intermingled with granular profiles. The former probably represent terminal axonal arborizations in the plane of sectioning and the latter probably those oriented perpendicular to it. Although the final decision as to whether these profiles really represent synaptic terminals awaits examinations at the electron microscopic level, the present definition of the fibers of passage and terminals seems to be appropriate [see 19, 21, 27–33].

The retinal projections of the himé salmon were mostly contralateral, but sparse ipsilateral projections were also seen. Extensive contralateral projections in the diencephalon and mesencephalon were grouped into seven major terminal areas: NAPv of the POA, nucleus opticus dorsomedialis (NODM) of Ebbesson [41], nucleus geniculatus lateralis (NGL), nucleus commissuralis posterioris (NCP), and nucleus opticus accessorius (NOA) of the diencephalon, and area pretectalis (AP) and optic tectum (TeO) of the mesencephalon.

### *Contralateral projections*

Optic nerves, consisting of thick fibers, decussated at the optic chiasm (OC), and formed contralateral main optic tract (mOT) (Figs. 1A–D, 2). The main optic tract ran dorsocaudally toward the optic tectum, and at the level just rostral to the habenula, divided into three tracts; tractus opticus medialis (TOM), tractus opticus intermedius (TOI), and tractus opticus lateralis (TOL) (Figs. 1E, 3).

#### (1) POA and dorsal part of telencephalon

At the level of the rostral pole of the NAPv,

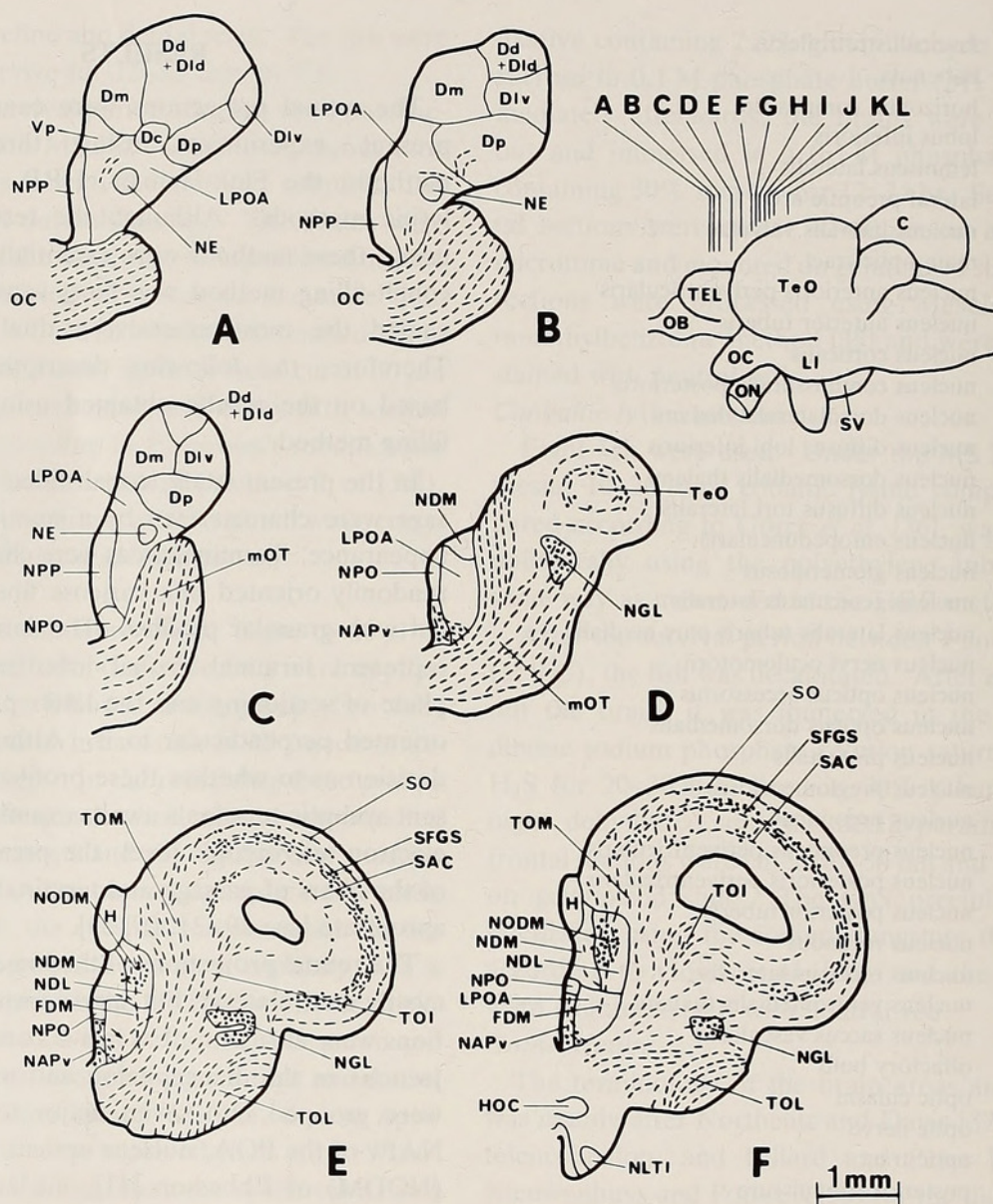

FIG. 1. Line drawings of frontal sections illustrating the retinal projections as determined using the cobaltic-lysine method. Dashes indicate cobalt-filled axons, while dots indicate cobalt-filled terminal fields. The inset shows the lateral view of the brain, and the levels of the sections are indicated.

several fine fibers branched from the main OT, ran dorsomedially in the ventral part of the LPOA, and terminated in the most rostral part of the NAPv (Figs. 1D, 4). Some of these fibers also terminated in the LPOA on the way to the NAPv. In some teleosts, this rostroventral part of the NAPv has been specifically named "the suprachiasmatic nucleus" [14, 19, 27]. After entering the NAPv, the fibers ran dorsocaudally along the ventricle and terminated in almost all parts of the NAPv (Fig. 1D-G). In the NPP and the NPO,

neither retinal fibers nor terminals were seen (Fig. 1A-G).

A few fine fibers were seen in the posterodorsal telencephalon (Dp) (Fig. 1B) and the lateral preoptic area near the nucleus entopeduncularis and lateral to the NPP (Fig. 1A-C).

(2) Other diencephalic and mesencephalic areas  
A) Nucleus geniculatus lateralis (NGL)

At the level of the habenula (H), the main OT entered the most rostral part of the NGL (Fig. 1D). The retinal terminals were seen in almost

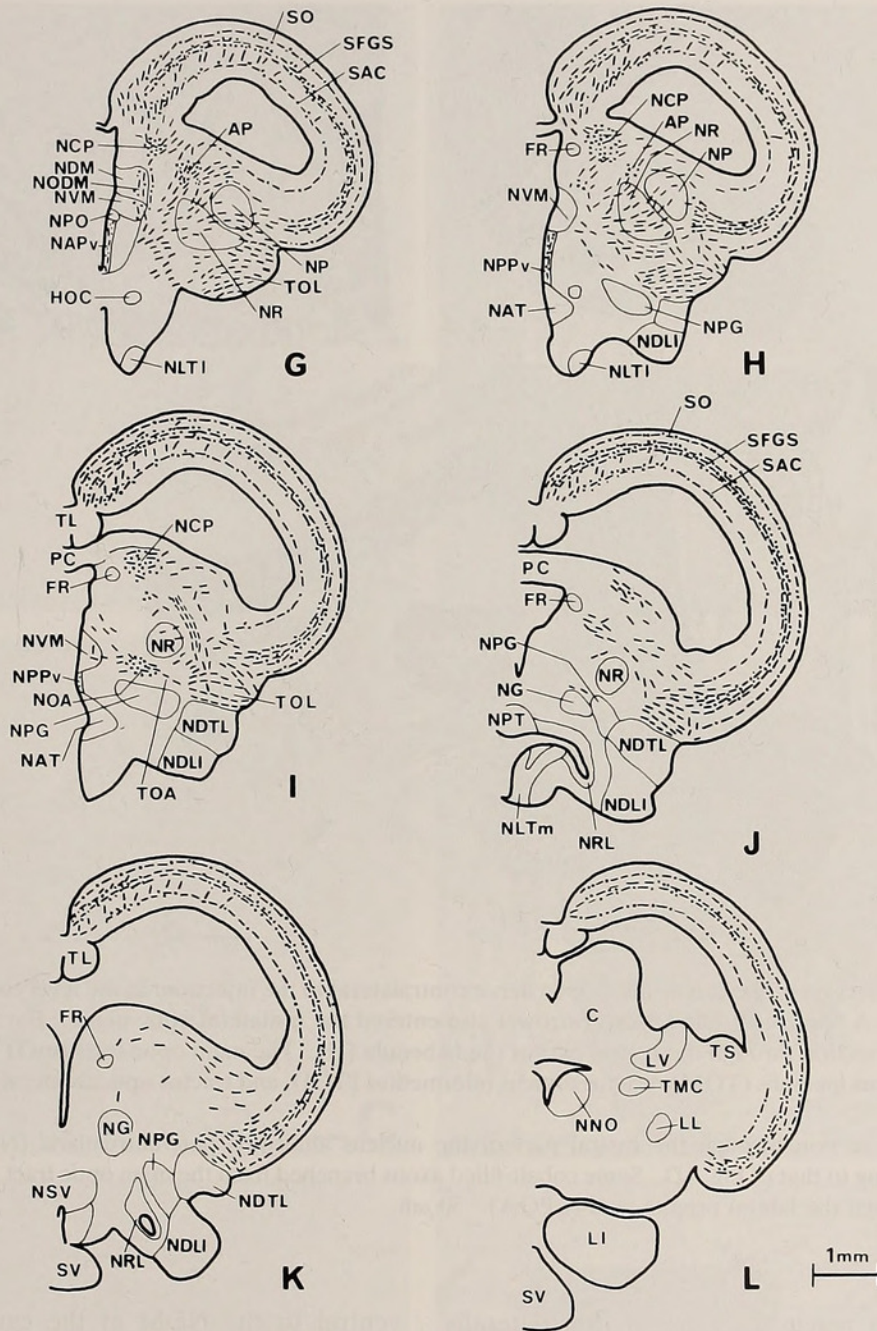

FIG. 1. Continued

entire part of the NGL, although the dorsolateral edge received heavier projections. In transverse sections both the NGL and the retinal terminal field appeared semilunar rostrally (Figs. 1D, 5A, B), U-shaped at the middle level with its opening facing medially (Figs. 1E, 3, 5C, D), and rectangular at the caudal level (Figs. 1F, 5E, F). Caudally, some fibers of the TOI passed through the NGL to enter the TeO. Recently, Braford and Northcutt

[14] renamed the NGL as the superficial pretectal parvocellular nucleus, because of its topography and the lack of projection to the telencephalon like the mammalian NGL.

#### B) Nucleus opticus dorsomedialis (NODM)

At more caudal level than the anterior margin of the NGL, a diffuse fiber bundle (fasciculus dorsomedialis tractus optici, FDM) branched from the medial margin of the TOM, ran dorsally through

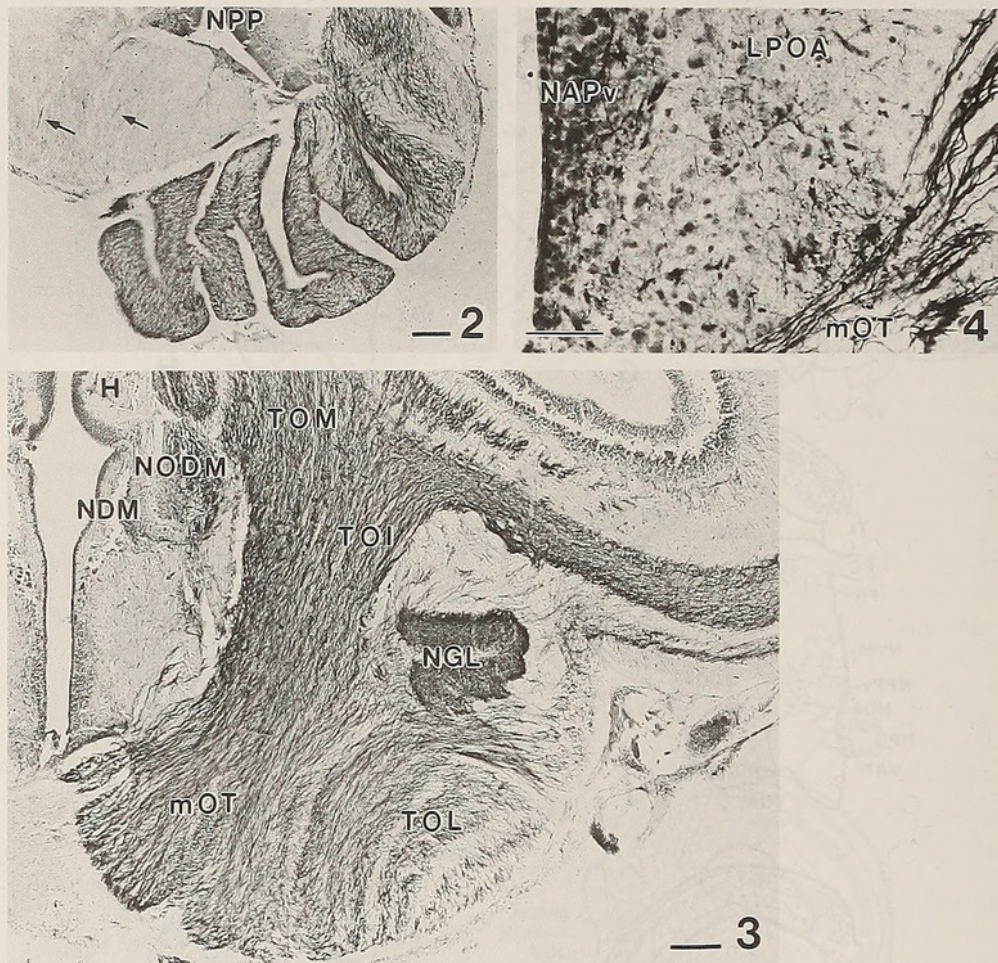

FIG. 2. Frontal section of the cobalt-filled optic nerve contralateral to the injection, at the level corresponding to that of Fig. 1A. A few cobalt-filled axons (arrows) also entered the ipsilateral optic nerve. Bar: 50  $\mu$ m.

FIG. 3. Frontal section through the rostral part of the habenula (H). The main optic tract (mOT) branched into the tractus opticus medialis (TOM), tractus opticus intermedius (TOI), and tractus opticus lateralis (TOL). Bar: 200  $\mu$ m.

FIG. 4. Frontal section through the rostral part of the nucleus anterioris periventricularis (NAPv), at the level corresponding to that of Fig. 1D. Some cobalt-filled axons branched from the main optic tract (mOT) to enter the NAPv through the lateral preptic area (LPOA). 50  $\mu$ m.

the LPOA, to reach the nucleus dorsolateralis thalami (NDL), and made a major termination area there (Figs. 1E, 3, 6A, B). In addition, a small branch of the FDM also terminated in the lateral part of the nucleus dorsomedialis thalami (NDM) (Fig. 1E-G). At about the same level as the FDM branched from the TOM, thick fibers branched from the TOM, ran dorsolaterally in the LPOA just lateral to the NAPv, and rejoined the TOM (arrow in Fig. 1E). Some of these fibers branched dorsally to contribute to the FDM. Some terminals were also seen in the nucleus ventromedialis thalami (NVM) which appeared

ventral to the NDM at the caudal level of the habenula (Fig. 1G). These terminal areas ranging from the NDL to the lateral part of the NDM and the NVM seem to correspond collectively to the nucleus opticus dorsomedialis (NODM) of Ebesson [41]. In the illustrations (Figs. 1, 3 and 6), the term "NODM" has been used in addition to "NDL", "NDM" and "NVM", to facilitate comparisons between Ebesson's results [41] and ours. However, we should notice that the both nomenclatures are based on different criteria; the NODM of Ebesson is a rather functional name, while the NDL, NDM and NVM are purely histological

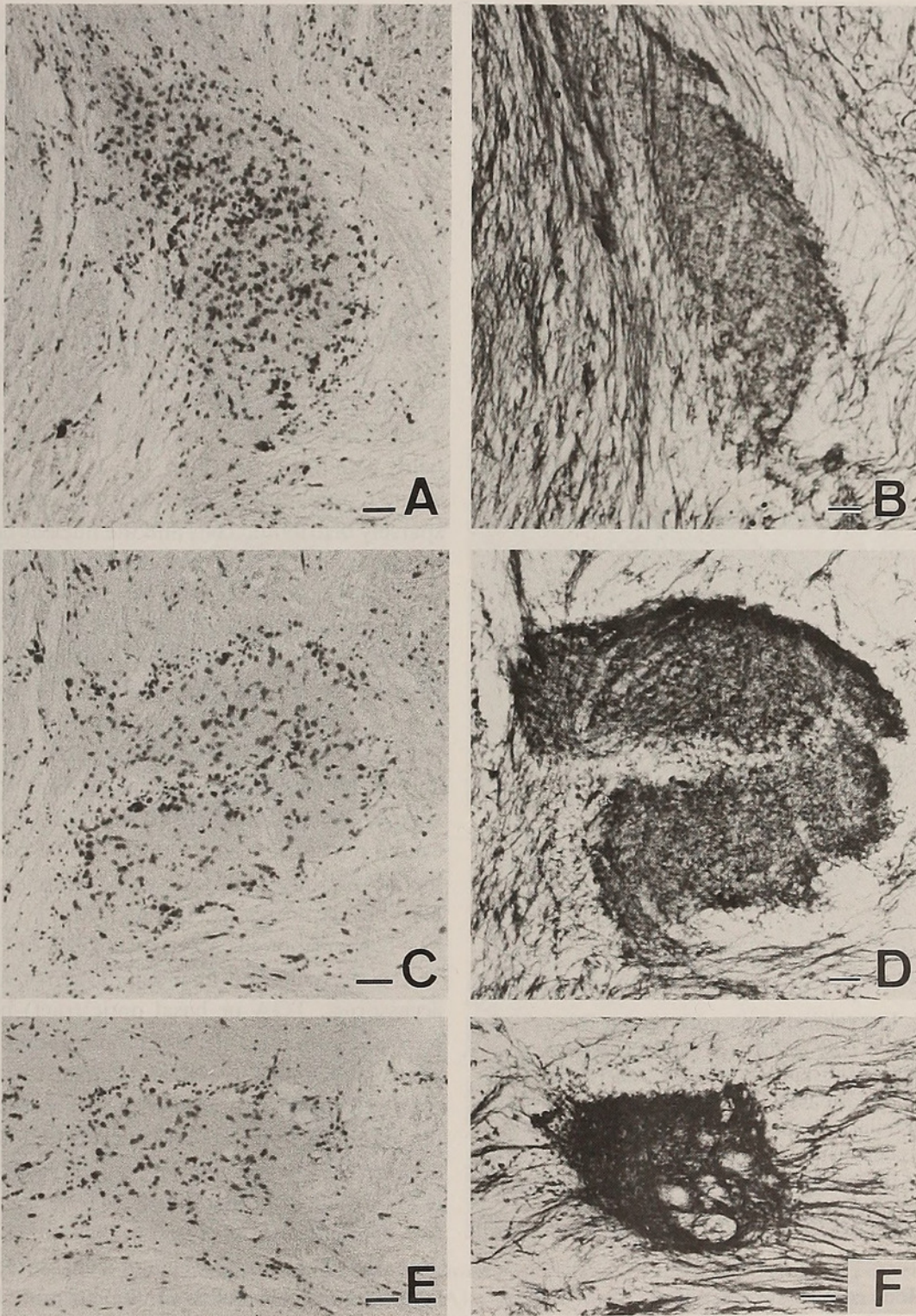

FIG. 5. Frontal sections of the Nissl-stained (A, C, E) and cobalt-labeled (B, D, F) nucleus geniculatus lateralis. A, B: rostral level, C, D: middle level, E, F: caudal level. Bar: 50  $\mu$ m.

ones. The NODM of the himé salmon continued caudally to the level just rostral to the posterior commissure (Figs. 1E-G, 7D). A small number of

fibers in the FDM ran dorsally through the NODM to enter the TeO, nucleus commissuralis posterioris and dorsal tegmentum (Fig. 1E-G).

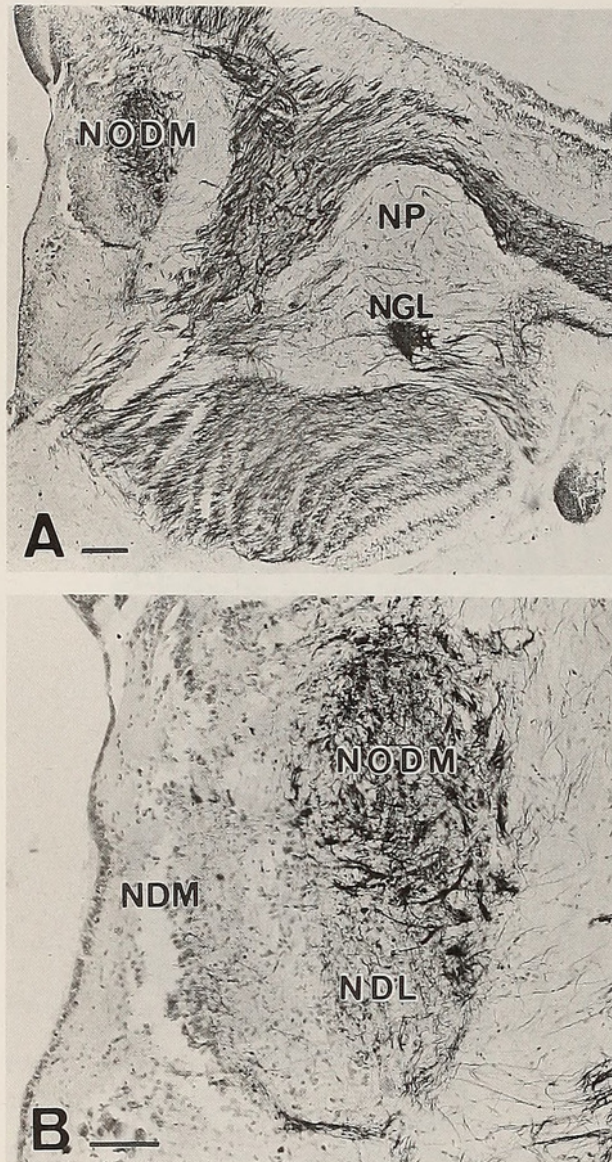

FIG. 6. A: Frontal section through the nucleus opticus dorsomedialis (NODM) and caudal part of the nucleus geniculatus lateralis (NGL). B: Higher magnification of the NODM shown in A. Cobalt-filled axon terminals of the NODM are distributed in the nucleus dorsolateralis thalami (NDL) and the lateral part of the nucleus dorsomedialis thalami (NDM). Bar: 200  $\mu$ m (A) and 50  $\mu$ m (B).

#### C) Nucleus commissuralis posterioris (NCP)

At the level caudal to the habenula, some fibers of the FDM ran through the NODM, entered the NCP, and terminated there (Figs. 1G-I, 7A, B). The NCP was located lateral to the fasciculus retroflexus (FR) and ventrolateral to the fibers of the posterior commissure, and was composed of sparsely distributed cells.

#### D) Nucleus posterioris periventricularis (NPPv)

At the level caudal to the horizontal commissure, the NAPv was gradually replaced caudally by the NPPv, which was situated dorsal to the nucleus anterior tubercis (NAT) and ventral to the NVM. Some retinal fibers entered the NPPv after running through the NAPv, and terminated there (Figs. 1H, I, 7A, C).

#### E) Area pretectalis (AP)

At the level where the NGL disappeared and the NCP appeared, the TOI entered the AP (Figs. 1G, 7D). Although the majority of the TOI fibers passed through the AP to the tegmentum and the TeO, some of them formed patch-like terminal fields within the AP (Figs. 1G, H, 7E). In Nissl-stained preparations, the AP was composed of sparsely distributed cells and the nuclear boundary was obscure. The AP was delineated medially by the NODM, dorsomedially by the NCP, ventrally by the nucleus rotundus (NR) which was a globular nucleus of closely packed small cells, and ventrolaterally by the nucleus preectalis (NP) which consisted of rather sparsely distributed large cells. Several discrete fiber bundles ran through the NR and the NP on their way to the TeO and the TOL, without terminating there (Figs. 1G-I, 7F). At the caudal part of the AP, a thick bundle connecting the AP and the TOL was seen dorsolateral to the NR (Fig. 1I, arrow in Fig. 7A).

#### F) Nucleus opticus accessorius (NOA)

A densely-packed fiber bundle (tractus opticus accessorius, TOA or basal optic tract) branched medially from the TOL and terminated in the area ventromedial to the NR and dorsal to the NPG (Figs. 1I, 7A). This area seems to correspond to the accessory or basal optic nucleus [15], although cells were scattered and the boundary was obscure in Nissl-stained preparations.

#### G) Optic tectum (TeO)

In the TeO, retinal fibers constituted three-layered terminal fields in the stratum opticum (SO), stratum fibrosum et griseum superficiale (SFGS) and stratum album centrale (SAC) (Figs. 1E-L, 8A). Small number of fibers in the SAC sometimes invaded the stratum periventriculare (SPV). Some fibers ran through the stratum griseum centrale (SGC) between the SAC and the SFGS (Fig. 8A-C). In the SO and SFGS, many

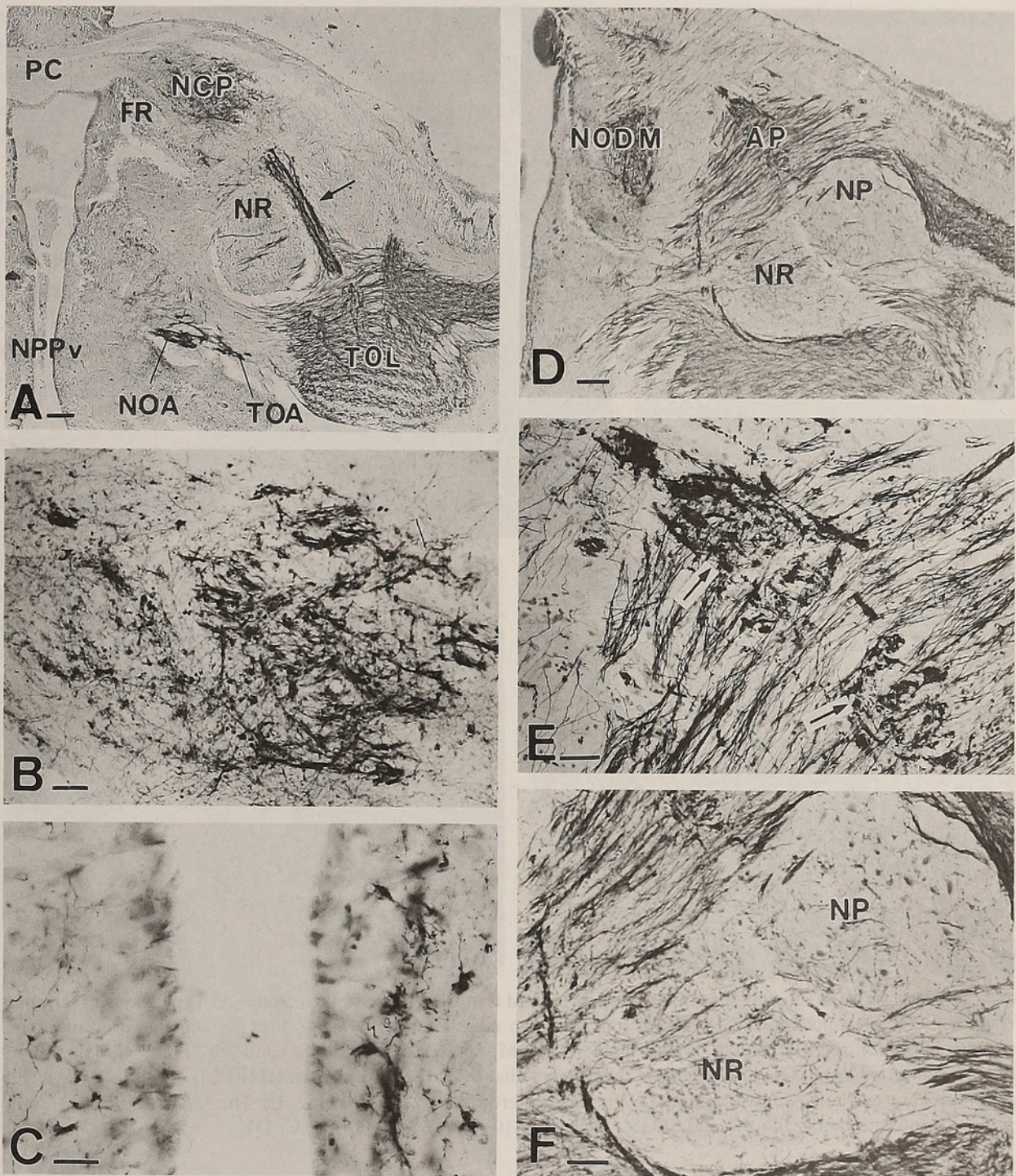

FIG. 7. A: Frontal section through the nucleus commissuralis posterioris (NCP), nucleus posterioris periventricularis (NPPv) and the nucleus opticus accessorius (NOA). A thick fiber bundle (arrow) connects the rostrally distributed area pretectalis (Fig. 7D) and the tractus opticus lateralis (TOL). B: Higher magnification of the terminal area in the NCP shown in A. C: Higher magnification of the axon terminals in the NPPv shown in A. D: Frontal section through the area pretectalis (AP) and the nucleus opticus dorsomedialis (NODM), at the level corresponding to that of Fig. 1G. E: Higher magnification of the AP shown in D. Cobalt-filled fibers formed patch-like terminal fields (arrows). F: Higher magnification of the nucleus rotundus (NR) and the nucleus pretectalis (NP) shown in D. Some cobalt-filled fibers passed through the NR and the NP. Bar: 200  $\mu$ m (A, D), 50  $\mu$ m (B, E) 20  $\mu$ m (C) and 100  $\mu$ m (F).

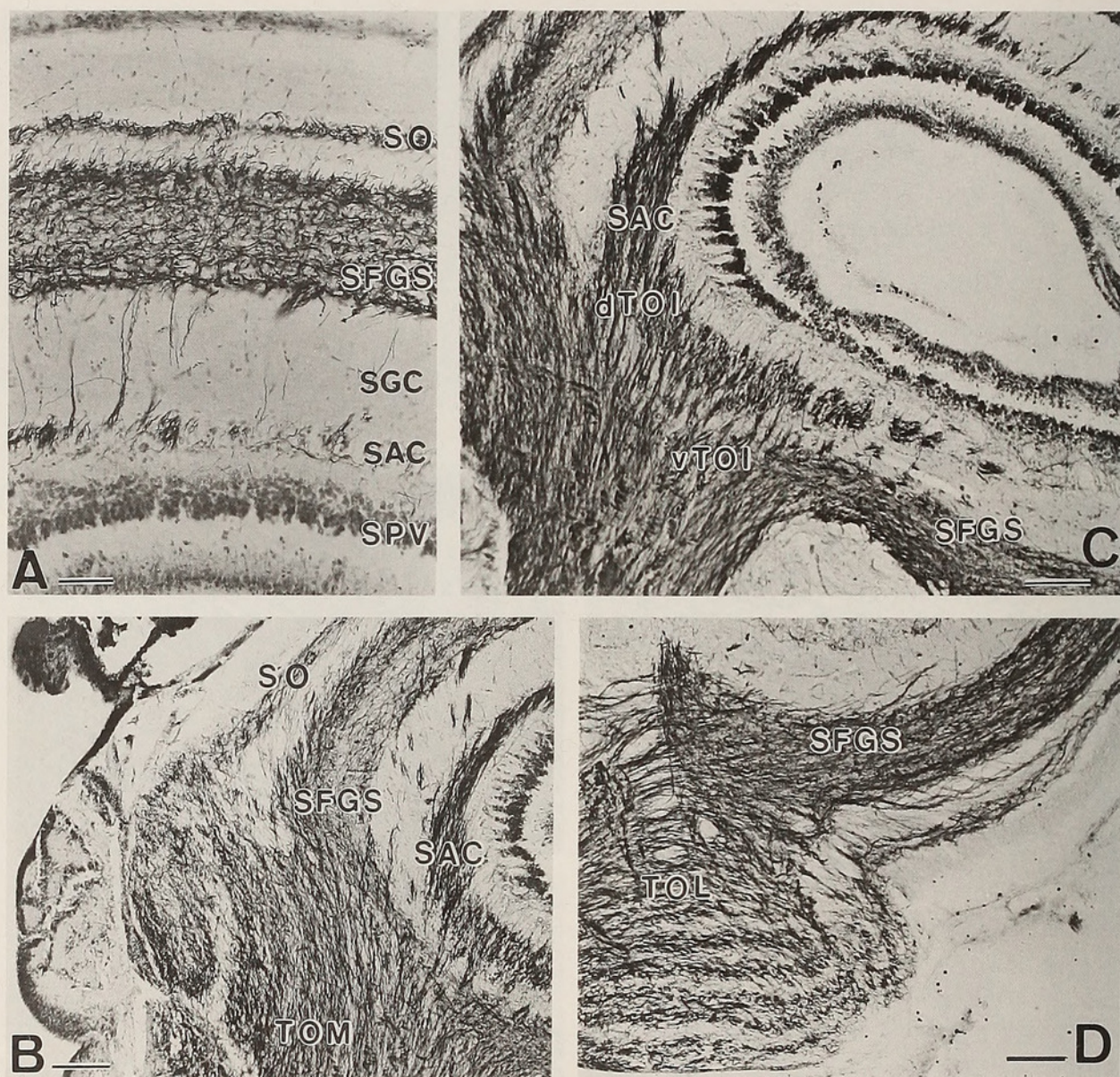

FIG. 8. Frontal sections showing the cobalt-filled axons and terminals in the optic tectum. A: Three-layered terminal fields in the stratum opticum (SO), stratum fibrosum et griseum superficiale (SFGS) and the stratum album centrale (SAC). B: The tractus opticus medialis (TOM) entered mainly the SO and the SFGS. C: The tractus opticus intermedius (TOI) branched into the dorsomedial (dTOL) and ventrolateral (vTOI) divisions. The dTOI mainly entered the SAC, while the vTOI mainly entered the SO and SFGS. D: The tractus opticus lateralis (TOL) entered mainly the SO and SFGS. Scale bar: 100  $\mu$ m (A), 20  $\mu$ m (B, C, D).

terminals were seen throughout the TeO. In the SAC, fibers and terminals were also distributed throughout the TeO, although more terminals were seen in the dorsomedial portion.

Fibers of the all three tracts (TOM, TOI, and TOL) contributed to these projections, although the course and the major stratum of termination were different among these tracts. The TOM entered the rostromedial portion of the TeO.

Majority of fibers in the TOM projected to the SO and SFGS, and some entered the SAC (Fig. 8B). The TOI was divided into the dorsomedial (dTOL) and ventrolateral (vTOI) branches at the entrance to the ventral portion of the TeO (Fig. 8C). The dorsomedial branch mainly entered the deep layer (SAC), while the ventrolateral branch ran through the tegmentum and mainly entered the intermediate layer (SFGS), and also made a minor projec-

tion to the deep layer (SAC). More caudally than the TOM and the TOI, the TOL entered the ventrolateral portion of the TeO. It terminated mainly in the SO and SFGS (Fig. 8D).

#### *Ipsilateral projections*

Ipsilateral retinal projections were observed in the NAPv, NODM, AP, NCP, and NOA, but not in the NGL and TeO, although they were fewer and sparser compared with the contralateral projections.

A few fibers were seen in the ipsilateral optic nerve at the optic chiasm (arrows in Fig. 2), which indicates the presence of retinal fibers running directly into the ipsilateral brain without decussating.

In the gray matter connecting both sides of the NAPv which made up the floor of the third ventricle, several recrossing fibers were seen running from the contralateral NAPv into the ipsilateral NAPv (arrowhead in Fig. 9). These recrossing fibers were seen rostrally from the level of the optic chiasm, and caudally to that of the horizontal commissure.

In the horizontal commissure, the posterior com-

missure, and the intertectal commissure, however, such recrossing fibers were never seen.

#### *Projection areas revealed by the Fink-Heimer and HRP methods*

##### (1) Fink-Heimer method

In the POA, anterogradely degenerating fibers and terminals were observed in the LPOA lateral to the NAPv, but none of these degenerating fibers entered the NAPv. Similarly, degenerations were not observed in the LPOA lateral to the NPP where several cobalt-labeled fibers were seen.

Among the six major terminal areas in the diencephalon and midbrain revealed by the cobalt-filling method, many degenerating terminals were observed in the NODM, NCP, NGL, AP, and TeO, but only a few degenerating terminals were seen in the NOA.

A few silver grains were seen in the ipsilateral LPOA and NODM, indicating the presence of terminals. Since they were very sparsely distributed, it was often difficult to discriminate them from the background.

##### (2) HRP method

Among the four HRP-application methods, the method using the polyethylene tube revealed the most extensive retinal projections. In these materials, many HRP-labeled fibers were seen in all the major terminal areas shown by the cobalt-filling method. However, ipsilateral projections were never observed.

## DISCUSSION

In the present study, the cobaltic-lysine method proved to be the most sensitive one, since the most extensive retinal projections were demonstrated by this method in comparison with the Fink-Heimer and HRP methods. Other similar cobalt-filling methods such as those using cobaltous-lysine [31–33] and cobalt chloride [30] have shown more extensive retinal projections than autoradiographic or anterograde degeneration methods in the goldfish, cichlid fish, and eel. Since it is not probable that the cobalt complex is transported transneuronally [31], the retinal projections shown in the present study can be regarded as truly primary projections.

In the himé salmon (the present study), the

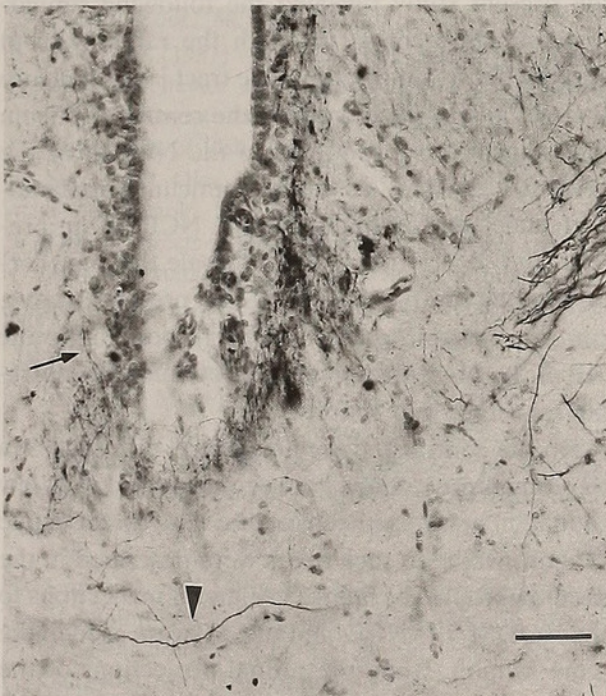

FIG. 9. Frontal section through the nucleus anterioris periventricularis (NAPv). Several cobalt-filled axons (arrowhead) recrossed to enter the NAPv (arrow) ipsilateral to the injected optic nerve. Scale bar: 50  $\mu$ m.

NAPv received direct bilateral retinal projections, although the ipsilateral projections were scarce. In the LPOA lateral to the NPP, several retinal fibers of passage, not terminals, were recognized. In the NPP and the NPO, neither the retinal fibers nor the terminals were seen.

The direct retinal projection to the MPOA has so far been reported in many teleost species, but somewhat different results have been obtained depending on the species and the experimental methods.

It has been shown in some teleosts that the nucleus opticus hypothalami (NOH), which seems to correspond to the NAPv, or a part of the NAPv of the present study from the cytoarchitectural similarity, receive bilateral [14, 19, 23, 30], or contralateral [16, 22] retinal projections. It has also been reported that the region which might correspond to the NAPv of the present study receives bilateral [17, 21, 26] and contralateral [18, 25] retinal projections. The present study showed that there was no direct retinal projections to the NPO. It has, however, been shown in several teleosts that the nucleus opticus hypothalamicus, pars magnocellularis (NOHpm) or the nucleus preopticus pars magnocellularis (NPM), which seems to correspond to the NPO of the present study from the cytoarchitectural similarity, receives bilateral [23] or contralateral [16, 24] retinal projections.

Presence of direct retinal projections in the NPP seems to be still controversial. Reperant and Lemire [23] have reported in cyprinids the direct retinal projections in the "vicinity of the contralateral wall of the third ventricle" rostral to the NOHpm, which possibly corresponds to the NPP of the present study. In the goldfish, Springer and Gaffney [31] have found, using the cobaltous-lysine method, that the retinal projections to the POA are "far more complex than previously considered", and have reported four major fiber distributions (H1-H4) within the POA. It is inferred from their illustrations that the NPO and the NAPv, but not the NPP receive the direct bilateral retinal projections in the goldfish.

The retinal projections have been examined in many teleost species using the anterograde degeneration methods [14–26], autoradiographic

method [14, 17, 21–23, 26, 27], horseradish peroxidase (HRP) method [19, 21, 27–29] and cobalt-filling method [30–33]. In spite of some minor differences, there seems to be a general agreement that the optic tectum (TeO) receives a major retinal projection, and several diencephalic and mesencephalic areas receive some minor retinal projections. Although the cytoarchitecture of the telencephalon and the preoptic area is basically similar among teleosts, there are some interspecific variations in that of the diencephalon and the mesencephalon. In addition, the ambiguity of the cytoarchitectural description and the lack of uniformity of nomenclature have made it very difficult to compare retinal projections in the diencephalon and the mesencephalon among different teleost species. Therefore, we focus on the comparison of the retinal projections in areas other than the MPOA between *Salmo* and *Oncorhynchus*.

The retinal projections of the rainbow trout (*Salmo gairdneri*) have been studied using the Fink-Heimer and the autoradiographic methods [22]. The comparison of retinal projections between the rainbow trout and the himé salmon in the present study revealed the following similarities and differences. In both the rainbow trout and the himé salmon, the optic tract is divided into three bundles. Furthermore, the centrum opticum thalamicum (corresponding to the NODM of the present study), centrum opticum thalamopretectale (corresponding to the NCP of the present study), centrum opticum basale thalami (corresponding to the NOA of the present study), centrum opticum pretectale (corresponding to the AP of the present study), and TeO receive contralateral retinal projections.

On the contrary, there are several differences in the retinal projections between the two: (a) A few retinal fibers were seen in the Dp of the himé salmon, while no such fibers were described in the rainbow trout. (b) Sparse ipsilateral projections to the NODM, the NCP, and the AP were seen in the himé salmon, while the retinal projections of the rainbow trout were completely contralateral. (c) In the himé salmon, the retinal fibers in the SO, SFGS and SAC were seen throughout the TeO. In the rainbow trout, however, the retinal fibers in the SAC were restricted in the dorsomedial part of

the TeO, although those in the SO and SFGS were seen throughout the TeO. (d) In the rainbow trout, the centrum opticum laterale thalami, medial to the area thalamica lateralis which seems to correspond to the nucleus rotundus of the present study, receives contralateral retinal projections.

It is a future problem to know how the visual informations conveyed from the retina to the projection areas clarified in the present study reach the brain regions involved in the sexual behavior (Vs-pVv, NPP, etc.).

#### ACKNOWLEDGMENTS

The authors wish to thank the staff of the Lake Chuzenji Fishery Associations for providing the fish.

#### REFERENCES

- 1 Takeuchi, H., Takei, K., Satou, M., Matsushima, T., Okumoto, N. and K. Ueda (1987) Visual cues as key stimuli for courtship behavior in male himé salmon (landlocked red salmon, *Oncorhynchus nerka*). *Anim. Behav.*, **35**: 936-939.
- 2 Newcomb, C. P. and Hartman, G. F. (1980) Visual signals in the spawning behavior of rainbow trout. *Can. J. Zool.*, **58**: 1751-1757.
- 3 Satou, M. (1987) A neuroethological study of reproductive behavior in the salmon. *Proceedings of the Third International Symposium on Reproductive Physiology of Fish*. 154-159.
- 4 Satou, M., Oka, Y., Fujita, I., Koyama, Y., Shiga, T., Kusunoki, M., Matsushima, T. and Ueda, K. (1982) Effects of brain lesion and electrical stimulation on sexual behavior in himé salmon (land-locked red salmon, *Oncorhynchus nerka*). *Zool. Mag.*, **91**: 459.
- 5 Satou, M., Oka, Y., Kusunoki, M., Matsushima, T., Kato, M., Fujita, I. and Ueda, K. (1984) Telencephalic and preoptic areas integrate sexual behavior in himé salmon (landlocked red salmon, *Oncorhynchus nerka*): Results of electrical brain stimulation experiments. *Physiol. Behav.*, **33**: 441-448.
- 6 Satou, M. and Ueda, K. (1982) Brain mechanisms of salmon sexual behavior. In "Mechanisms of sexual behavior". Ed. by E. Ohnishi and T. Hisada, Sangyo-Tosho, Tokyo, pp. 5-19.
- 7 Demski, L. S. and Knigge, K. M. (1971) The telencephalon and hypothalamus of the bluegill (*Lepomis macrochirus*): evoked feeding, aggressive and reproductive behavior with representative frontal sections. *J. Comp. Neurol.*, **143**: 1-16.
- 8 Koyama, Y., Satou, M., Oka, Y. and Ueda, K. (1984) Involvement of the telencephalic hemispheres and the preoptic area in sexual behavior of the male goldfish, *Carassius auratus*: A brain-lesion study. *Behav. Neural. Biol.*, **40**: 70-86.
- 9 Kyle, A. L. and Peter, R. E. (1982) Effects of forebrain lesions on spawning behavior in the male goldfish. *Physiol. Behav.*, **28**: 1103-1109.
- 10 Kyle, A. L., Stacey, N. E. and Peter, R. E. (1982) Ventral telencephalic lesions: effects on bisexual behavior, activity, and olfaction in the male goldfish. *Behav. Neural. Biol.*, **36**: 229-241.
- 11 Macey, M. J., Pickford, G. E. and Peter, R. E. (1974) Forebrain localization of the spawning reflex response to exogenous neurohypophyseal hormones in the killifish, *Fundulus heteroclitus*. *J. Exp. Zool.*, **190**: 269-280.
- 12 Davis, R. E. and Kassel, J. (1983) Behavioral functions of the teleostean telencephalon. In "Fish Neurobiology, Vol. 2". Ed. by R. E. Davis and R. G. Northcutt, University of Michigan Press, Ann Arbor, pp. 237-264.
- 13 Demski, L. S. (1983) Behavioral effects of electrical stimulation of the brain. In "Fish Neurobiology, Vol. 2". Ed. by R. E. Davis and R. G. Northcutt, Univ. of Michigan Press, Ann Arbor, pp. 317-360.
- 14 Braford, Jr. M. and Northcutt, R. G. (1983) Organization of the diencephalon and pretectum of the ray-finned fishes. In "Fish Neurobiology, Vol. 2". Ed. by R. E. Davis and R. G. Northcutt, Univ. of Michigan Press, Ann Arbor, pp. 117-163.
- 15 Campbell, C. B. G. and Ebbesson, S. O. E. (1969) The optic system of a teleost: *Holocentrus* re-examined. *Brain Behav. Evol.*, **2**: 415-430.
- 16 Ebbesson, S. O. E. (1968) Retinal projections in two teleost fishes (*Opsanus tau* and *Gymnothorax funebris*). An experimental study with silver impregnation methods. *Brain Behav. Evol.*, **1**: 134-154.
- 17 Ebbesson, S. O. E. and Ito, H. (1980) Bilateral retinal projections in the black piranha (*Serrasalmus niger*). *Cell Tissue Res.*, **213**: 483-495.
- 18 Ebbesson, S. O. E. and O'Donnel, D. (1980) Retinal projections in the electric catfish (*Malapterurus electricus*). *Cell Tissue Res.*, **213**: 497-503.
- 19 Fernald, R. D. (1982) Retinal projections in the African cichlid fish, *Haplochromis burtoni*. *J. Comp. Neurol.*, **206**: 379-389.
- 20 Gulley, R. E., Cochran, M. and Ebbesson, S. O. E. (1975) The visual connections of the adult flatfish, *Achirus lineatus*. *J. Comp. Neurol.*, **162**: 309-320.
- 21 Meyer, D. L. and Ebbesson, S. O. E. (1981) Retinofugal and retinopetal connections in the upside-down catfish (*Synodontis nigriventris*). *Cell Tissue Res.*, **218**: 389-401.
- 22 Pinganaud, G. and Clairambault, P. (1979) The visual system of the trout *Salmo irideus* Gibb. A

- degeneration and radioautographic study. *J. Hirnforsch.*, **20**: 413-431.
- 23 Reperant, J. and Lemire, M. (1976) Retinal projections in cyprinid fishes: A degeneration and radioautographic study. *Brain Behav. Evol.*, **13**: 34-57.
  - 24 Sharma, S. C. (1972) The retinal projections in the goldfish. An experimental study. *Brain Res.*, **39**: 213-223.
  - 25 Vanegas, H. and Ebbesson, S. O. E. (1973) Retinal projection in the perch-like teleost *Eugerres plumieri*. *J. Comp. Neurol.*, **151**: 331-358.
  - 26 Voneida, T. J. and Sligar, C. M. (1976) A comparative neuroanatomic study of retinal projections in two fishes: *Astyanax hubbsi* (the blind cave fish), and *Astyanax mexicanus*. *J. Comp. Neurol.*, **165**: 89-106.
  - 27 Prasada Rao, P. D. and Sharma, S. C. (1982) Retinofugal pathways in juvenile and adult channel catfish, *Ictalurus (Ameiurus punctatus)*: An HRP and autoradiographic study. *J. Comp. Neurol.*, **210**: 37-48.
  - 28 Presson, J., Fernald, R. D. and Max, M. (1985) The organization of retinal projections to the diencephalon and pretectum in the cichlid fish, *Haplochromis burtoni*. *J. Comp. Neurol.*, **235**: 360-374.
  - 29 Rajendra Babu, P. and Prasada Rao, P. D. (1988) Retinal projections in the catfish, *Mystus vittatus* (Bloch) as revealed by tracer studies with horseradish peroxidase. *Cell Tissue Res.*, **253**: 259-262.
  - 30 Ekström, P. (1982) Retinofugal projections in the eel, *Anguilla anguilla* L. (Teleostei), visualized by cobalt-filling technique. *Cell Tissue Res.*, **225**: 507-524.
  - 31 Springer, A. D. and Gaffney, J. S. (1981) Retinal projections in the goldfish: a study using cobaltous-lysine. *J. Comp. Neurol.*, **203**: 401-424.
  - 32 Springer, A. D. and Mednick, A. S. (1985) Retinofugal and retinopetal projections in the cichlid fish *Astronotus ocellatus*. *J. Comp. Neurol.*, **236**: 179-196.
  - 33 Springer, A. D. and Mednick, A. S. (1985) Topography of the retinal projections to the superficial pretectal parvicellular nucleus of goldfish: A cobaltous-lysine study. *J. Comp. Neurol.*, **237**: 239-250.
  - 34 Ebbesson, S. O. E. (1970) The selective silver impregnation of degenerating axons and their synaptic endings in nonmammalian species. In "Contemporary research methods in neuroanatomy". Ed by W. J. H. Nauta and S. O. E. Ebbesson, Springer-Verlag, Berlin, pp. 132-161.
  - 35 Mesulam, M. M. (1978) Tetramethyl benzidine for horseradish peroxidase neurohistochemistry: A non-carcinogenic blue reaction-product with superior sensitivity for visualizing neural afferents and efferents. *J. Histochem. Cytochem.*, **26**: 106-117.
  - 36 Görös, T., Antal, M., Oláh, E. and Székely, G. (1979) An improved cobalt labeling technique with complex compounds. *Acta biol. Acad. Sci. hung.*, **30**: 79-86.
  - 37 Northcutt, R. G. and Davis, R. E. (1983) Telecephalic organization in ray-finned fishes. In "Fish Neurobiology. Vol. 2". Ed. by R. E. Davis and R. G. Northcutt, University of Michigan Press, Ann Arbor, pp. 203-236.
  - 38 Billard, R. and Peter, R. E. (1982) A stereotaxic atlas and technique for nuclei of the diencephalon of rainbow trout (*Salmo gairdneri*). *Reprod. Nutr. Develop.*, **22**: 1-25.
  - 39 Nieuwenhuys, R. and Pouwels, E. (1983) The brain stem of actinopterygian fishes. In "Fish Neurobiology, Vol. 1". Ed. by R. G. Northcutt and R. E. Davis, University of Michigan Press, Ann Arbor, pp. 25-88.
  - 40 Vanegas, H., Ebbesson, S. O. E. and Laufer, M. (1984) Morphological aspects of the teleostean optic tectum. In "Comparative Neurology of the Optic Tectum". Ed. by H. Vanegas, Plenum Press, New York/London, pp. 93-120.
  - 41 Ebbesson, S. O. E. (1972) A proposal for a common nomenclature for some optic nuclei in vertebrates and the evidence for a common origin of two such cell groups. *Brain Behav. Evol.*, **6**: 75-91.



Shiga, Takashi et al. 1989. "Retinal Projections in the Hime Salmon (Landlocked Red Salmon, *Oncorhynchus nerka*) : Physiology." *Zoological science* 6, 885–898.

**View This Item Online:** <https://www.biodiversitylibrary.org/item/125322>

**Permalink:** <https://www.biodiversitylibrary.org/partpdf/71752>

**Holding Institution**

Smithsonian Libraries and Archives

**Sponsored by**

Biodiversity Heritage Library

**Copyright & Reuse**

Copyright Status: In Copyright. Digitized with the permission of the rights holder.

License: <http://creativecommons.org/licenses/by-nc-sa/3.0/>

Rights: <https://www.biodiversitylibrary.org/permissions/>

This document was created from content at the **Biodiversity Heritage Library**, the world's largest open access digital library for biodiversity literature and archives. Visit BHL at <https://www.biodiversitylibrary.org>.